



A new case of the pilomatrixoma rare in the preauricular region and review of series of cases

Tiago Novaes Pinheiro¹ · Flavio Têndolo Fayad² · Pedro Arantes³ · Francine Benetti⁴ · Gustav Guimarães⁵ · Luciano Tavares Angelo Cintra⁴

Received: 24 May 2018 / Accepted: 26 September 2018
© Springer-Verlag GmbH Germany, part of Springer Nature 2018

Abstract

Pilomatrixoma is considered a rare benign tumor arising from the hair follicle, most common in the head and neck region, but it is rarely diagnosed on a clinical basis. This report describes a new case of giant pilomatrixoma in a 36-year-old female patient. The nodule was localized in the preauricular area on the right side, appearing as a slow-growing, fixed, painless, with a hardened consistency, unusual giant (4.5 cm). A cone-beam computed tomography (CBCT) examination showed a slightly hyperdense lesion, and fine-needle aspiration cytology (FNAC) revealed peripheral blood and mononucleated inflammatory cells. After enucleation of lesion, a diagnosis of pilomatrixoma was confirmed. The differential diagnosis of pilomatrixoma is broad, because its characteristics also can be found in other lesions common to the head and neck. Thus, a lesion in the head and neck, adherent to the skin, and well demarcated, mainly in the young and in females, should be suspected as pilomatrixoma.

Keywords Pilomatrixoma · Pilomatrixoma · Calcifying epithelioma of Malherbe · Head and neck · Skin

Introduction

Pilomatrixoma, also known as pilomatrixoma, is a rare benign tumor, arising from the hair follicle, with an estimated incidence of 1 in 1000 skin biopsies [1]. The lesion usually occurs in the upper extremities, as in the head and neck region, and is rarely diagnosed clinically [2].

Typically, the pilomatrixoma is described as a firm, painless, well-defined solitary nodule, which may have a bluish-red coloration [3]. The size normally ranges from 0.5 to

4.5 cm in diameter, and the highest incidence is found in children and females [3].

Its histopathological aspects include irregular epithelial cells agglomerated in islands, presence of the shadow cells (named “ghost” cells), and areas of calcification [1]. Although it is well known by dermatologists and pathologists, it can sometimes be confused by clinicians with a malignant neoplasm, resulting in unnecessary extensive surgery [1, 4]. When present over the preauricular area, it can be confused with lesions of the parotid gland [4]. We are reporting a case of pilomatrixoma presenting as a subcutaneous nodule of the preauricular region.

✉ Luciano Tavares Angelo Cintra
lucianocintra@foa.unesp.br

¹ Oral Pathology and Oral Medicine, Amazonas State University, Manaus, AM 69050-010, Brazil

² Maxillofacial Surgery, Amazonas State University, Manaus, AM 69050-010, Brazil

³ Maxillofacial Surgery, Amazonas State University Maxillofacial Surgery Residency, Manaus, AM 69050-010, Brazil

⁴ Endodontics, School of Dentistry, São Paulo State University (Unesp), Araçatuba, SP 16015-050, Brazil

⁵ Periodontics, School of Dentistry, University Center São Lucas, Porto Velho, RO 76804-295, Brazil

Case report

A 36-year-old female visited our university complaining of slow-growing, painless nodule in the preauricular area and mandibular angle on the right side, which the patient had noticed for about 14 months (Fig. 1). No other relevant medical information was identified in the patient’s clinical history.

Upon physical examination, a 4.5-cm fixed, painless nodule with a hardened consistency was observed near the tail of the right parotid gland (Fig. 1). Milking the gland showed clear, unchanged salivary flow without pain.



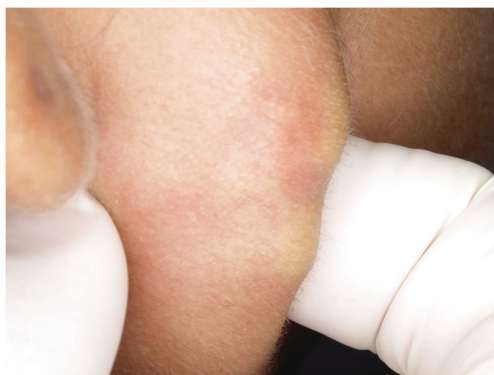

Fig. 1 Nodule in the preauricular area and mandibular angle on the right side with 4.5-cm diameter

At cone-beam computed tomography (CBCT) examination, it was possible to see, with intermediate electrodensity, the lesion and small focal areas hyperdense. The lesion was measured with software Ozirix v.5.0 32-bit and showed an approximate area of 1.4 cm² and approximately 4.5-cm length as the largest (Fig. 2a–d).

Fine-needle aspiration cytology (FNAC) revealed only peripheral blood and mononuclear inflammatory cells. It was decided to perform the surgical resection under general anesthesia, with a retromandibular incision (Hinds' access), dissection, and enucleation of lesion.

The lesion was localized in the subcutaneous region above the platysma, limited by delicate hair tissue. The dissection preserved the mandibular branch of the right facial nerve and, after excision, planes were sutured (Fig. 3a).

The anatomic sample obtained showed well-defined, encapsulated, yellow-white tumor, measuring approximately 4.5 cm in greatest diameter (Fig. 3b). Histological sections revealed a tumor mass with the central area rich in stratified squamous epithelium forming multiple cystic areas. The central zones contained sheets of amorphous eosinophilic cells with ghosted clear nuclei ("shadow cells"). Focal areas of dystrophic calcification also were present. The periphery of the tumor was surrounded by a thin capsule of the organized conjunctive tissue (Fig. 4). A diagnosis of pilomatrixoma was made.

The patient recovered uneventfully, and no recurrence has been noted 12 months later.

Discussion

Pilomatrixoma was first described in 1880 [5] as a benign neoplasm of sebaceous gland or epithelioma calcifying of the sebaceous glands, because these who was thought to be its origin [4, 6]. Since then, it was named calcifying epithelioma of Malherbe, referring to the author who described the tumor [5]. In 1949, it was suggested that the tumor originated

from cells present in the hair follicle [7], and, in 1961, the term pilomatrixoma was proposed to emphasize the lesion origin [8], avoiding the term "epithelioma," which has a connotation with malignancy [3, 9].

It is an unusual benign neoplasm, slow-growing, present for months or years before diagnosis. It manifests as cutaneous, firm lesions of the upper extremities [6], where the head and neck are the most common sites [10]. Although most masses measure less than 1.5 cm in diameter, lesions with 13.5 cm were reported in literature [4]. The nodule presented in our case report had approximately 4.5-cm diameter as the largest, having higher volume than presented in most of the cases in literature, and classified as giant [11].

It typically appeared as a solitary mass, as is the case of our patient. In cases of the multiple lesions [10], it is suspected of related Gardner, Turner, Rubinstein–Taybi, or Churg–Strauss syndromes, besides xeroderma pigmentosum or sarcoidosis [3, 10]. The presence of calcification gives firm characteristic to lesion, with irregular angulated shapes when stretched, called "tent sign" [2].

The variant morphology of pilomatrixoma, sometimes similar to more common lesions, induces to difficulty to establish a clinical diagnosis [6]. The bluish-red discoloration overlying skins, due to dilated blood vessels [3], may confuse with hemangiomas [2]. Presence of tenderness in a firm subcutaneous swelling may lead to make a clinical diagnosis as neural tumor-like neurofibromas [2]. Other differential diagnosis previously reported includes lymphadenitis [12]; sebaceous, dermoid, and epidermoid cysts [1, 6, 10]; parotid tumor [1]; atheroma [13]; keratoacanthoma; fibroxanthoma; atypical infections by mycobacteria; sinuses; ossifying hematoma; tumor of giant cell; or chondroma [6, 10], besides malignant lesions such as squamous cell carcinoma [6], carcinoma matricial, carcinoma basocelular, and malignant melanoma [14].

Adenoid cystic carcinomas, also of slow growth, are most common in the minor salivary glands and appear as masses involved in glands, submucosal and smooth, overlying ulcerations [15], which could invade bone or a perineural spread, leading to pain [15]. FNAC shows round to ovoid basaloid cells with hyperchromatic nuclei, besides globules of mucus, and the treatment is local resection, and radiation therapy or chemotherapeutic for advanced disease statuses [15].

Among the benign neoplasms of the salivary gland, the pleomorphic adenoma in the parotid gland is the most common [16, 17] and is considered in the differential diagnosis of the pilomatrixoma [16]: sessile nodule, slow and asymptomatic growth, well delimited, and firm palpation. May be by reduction of salivary flow. It affects females more than males but is commonly seen in the third to sixth decades of life [18].

Fig. 2 **a** Coronal, **b** axial, and **c** sagittal CBCT (non-contrast) scan of the head and neck. **d** Lateral three-dimensional CBCT imaging shows a tumor mass



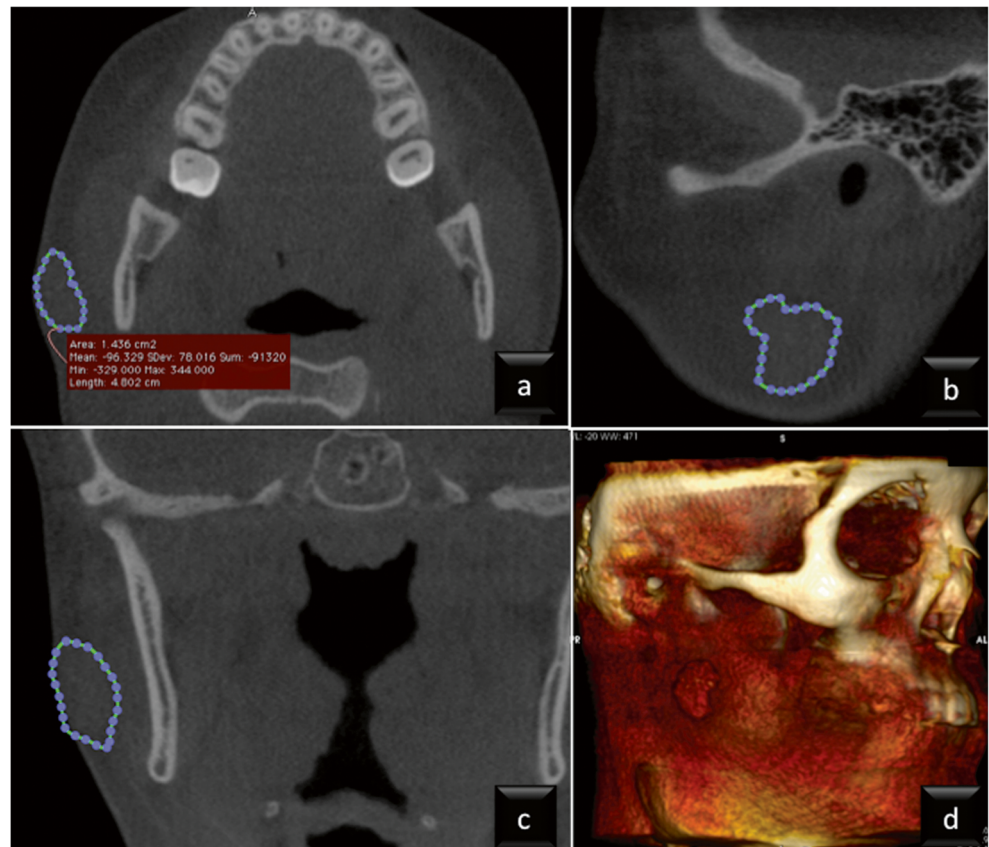

FNAC has been utilized. However, it is argued that the presence of ghost cells in the aspirate is difficult, which impairs the correct diagnosis [2, 10]. That is because the yield may contain numerous keratinized squamous cells and few basaloid and shadow cells, or the aspirate is made in an early lesion, giving basaloid cells and absence of other components [2]. In our case, FNAC revealed only peripheral blood and eventual leukocytes mononucleated.

The use of radiographs can help identify calcifications but is considered of low diagnostic value by superficial location of

pilomatrixoma [10]. There have also been reports of the use of computed tomography (CT) or magnetic resonance imaging (MRI) [1, 10, 19].

CT demonstrates sharply demarcated mass of soft tissue density containing micro-calcifications. However, these characteristics also can be found in other lesions, as in the sebaceous cysts, foreign body reaction, and metastatic bone formations [6]. Thus, imaging CT has been used mainly for differentiating preauricular tumors from parotid tumors or large and aggressive tumors [1].

Fig. 3 **a** Intraoperative photograph of tumor mass with intact capsule. **b** Surgical specimen (approximately 4.5-cm diameter as the largest)

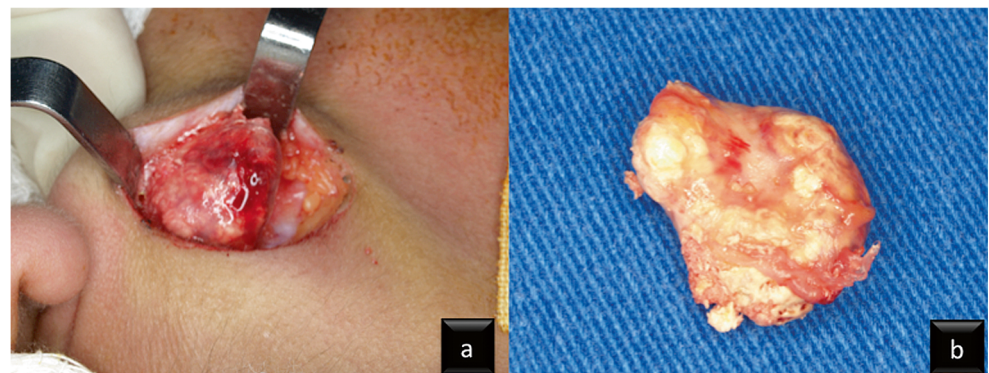

Fig. 4 Histopathological image. **a** Hair follicle basal cells (arrow) and cystic cavity. **b** Islands with basaloid cells (arrows). **c, d** Areas of calcification (asterisks) and ghost cells (star). [H.E., $\times 50$, $\times 100$]



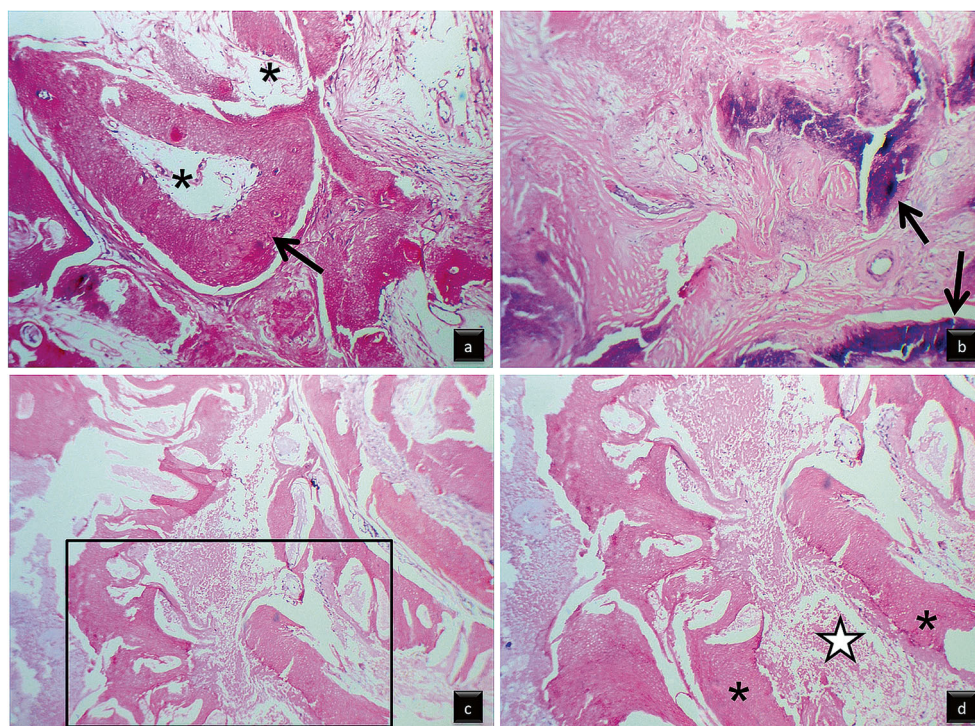

The MRI revealed that the lesion presented as a homogenous mass for pilomatixoma [10], and no demonstrate specific features, like this has not been used to definitive diagnostic [6]. We utilized CBCT imaging and proved with histopathological evaluation. The ultrasound also has demonstrated good accuracy rates for diagnosis of the pilomatixoma, because it shows characteristic results, as heterogeneous echotexture, the posterior shadowing, ovoid complex mass, and focus of subcutaneous fat [6].

Table 1 presents the diagnostic methods and preoperative diagnosis of the 77 case reports, with 42 in the preauricular region. In these 77 cases, only 20 included pilomatixoma in the preoperative diagnosis. The diagnostic methods included CT imaging, FNAC, fluorodeoxyglucose-positron emission tomography (FDG-PET/CT) scan, MRI, ultrasonography, test for paraphenylenediamine (PPD), radiograph exams, and histologic examination.

The more reliable method of diagnosis is histopathological evaluation. Often, pilomatixoma is located in the lower dermis [1], and the histological pattern seen is of a well-circumscribed nodule-cystic tumor [6, 10]. This nodule usually is surrounded by a connective tissue, with irregular islands of epithelial cells; in the center are ghost cells and, in the periphery, the basaloid cells [6, 10].

As the tumor matures, these basaloid cells of the periphery of the tumor that have attempted to produce hair keratinize and degrade centrally forming the anucleated ghost, called ghost cells [6, 10]. The age of the tumor could be stipulated by proportion of shadow cells to basophilic cells, where younger

lesions have greater numbers of proliferating basophilic cells [1]. Recently, the expression of interleukin-8 (IL-8), IL-8 receptor alpha (CXCR1), and IL-8 receptor beta (CXCR2) in pilomatixomas has been found, which may help in the definition of future diagnoses [32].

Presence of the keratinized debris can produce foreign body reactions. Also, areas of calcification within the shadow cell regions can be found. However, only shadow cells are not sufficient for the diagnosis [6], and presence of basaloid cells or ghost cells need not be present in all the cases of pilomatixoma, making the diagnosis difficult [2].

The transition of the pilomatixoma to his malignant version is exceedingly rare. According Zloto and colleagues [3], to date, his publication of 101 cases of pilomatix carcinoma has been reported. Pilomatix carcinoma shows male predominance and is common in the elderly [2, 3, 6].

As is not observed the spontaneous regression of the pilomatixoma tumors, surgical excision is sufficient as treatment, with good prognosis [6] and recurrence uncommon [3, 6, 27]. Yoshimura and colleagues [13], analyzing 37 pilomatixoma tumors, observed that the treatment was by enucleation in 29, and seven included the removal of the overlying skin. There was no recurrence during a follow-up period of 43 months.

In summary, we observe that the case reports of pilomatixomas increased in the last years, but yet have been considered in the differential diagnosis of these lesions. Thus, pilomatixomas are frequently misdiagnosed. The clinical difficulty distinguishing pilomatixomas from more common

Table 1 Reported cases of pilomatricoma in preauricular region

Reference	Year	Age	Gender	Region reported	Size	Diagnostic methods	Preoperative diagnosis
Bemier et al. [20]	2017	30 m	F	Preauricular	?	Histopathological examination	Skin-colored papulonodules
Bajpai et al. [21]	2016	28 y	F	Preauricular	?	Ultrasoundography, histological examination	Pleomorphic adenoma, pilomatricoma and neurogenic tumors with dystrophic calcification
Dutta and Chatterjee [22]	2016	10 y	F	Preauricular	3.5 cm × 3.0 cm	Ultrasoundography, FNAC, histopathological examination	Pleomorphic adenoma
Bellafiore et al. [23]	2016	65 y	F	Preauricular	2.5 cm	FNAB, Papanicolaou and May-Grunwald-Giemsa stainings, immunohistochemical, PET, histological examination	Benign mixed tumor of the parotid gland, squamous carcinoma
Aydin et al. [16]	2016	23 y	M	Preauricular	4 × 3 cm	Antibiotic therapy, ultrasoundography, MRI, FNAB, histologic examination	Pleomorphic adenoma
Whitmore and Cohen [10]	2012	10 y	F	Preauricular	4.4 cm × 2.5 cm × 0.7 cm	CT, antibiotic therapy, PPD, chest x-ray, pathological examination	Lyme disease, dermoid cyst, enlarged lymph node
Bhatt et al. [24]	2012	56 y	M	Preauricular	?	FNAB, histological examination, FDG-PET/CT scan	Poorly differentiated carcinoma
Rachakonda et al. [12]	2010	8 m	M	Preauricular	2–3 cm	Antibiotic therapy, FNAB, histologic examination	Lymphadenitis
Hwang et al. [25]	2005	1 to 21 y (mean 6.9 y)	?	9—neck 5—cheek	6.4–24 mm (mean 13.4 mm)	Ultrasoundography, pathological examination	Dermoid or epidermal cyst, granuloma, lymph node hyperplasia and hemangioma
Just et al. [19]	2005	6 y	?	2—preauricular			
Yuca et al. [26]	2004	65 y	M	4—Extremity			
Silva et al. [27]	2003	25 y	F	Preauricular	1.4 cm × 0.7 cm × 0.7 cm	Ultrasoundography, MRI	?
Sari et al. [28]	2002	14 m	F	Preauricular	6 cm × 4 cm	Histopathological examination	?
Phyu and Bradley [29]	2001	51 y	M	Nasolabial fold	1.5 cm × 1.0 cm × 0.8 cm	Panoramic radiograph, FNAB, histopathological examination	Benign tumor
Lee et al. [1]	2000	34 y	F	Preauricular	?	Histopathological examination	Pilomatricoma
Yoshimura et al. [13]	1997	16 y	M	Infrahyoid neck	1.5 cm	FNAC, diagnostic imaging	Pilomatricoma
Ooi et al. [30]	1992	Mean 23 y	Most F	37: 22—preauricular region	1 cm × 1 cm 1.5 cm × 2 cm 3 cm × 4 cm	CT, histopathological examination CT, histopathological examination CT, histopathological examination	?
Yoshimura and Oka [31]	1990	14 y	M	Preauricular	5–30 mm	Histopathological examination	18—pilomatricoma
Makek et al. [4]	1989	14 y	F	Preauricular	6 cm 30 mm × 25 mm × 13 mm 2 cm × 1.5 cm	CT, ultrasoundography Aspiration cytology, histological examination	Skin tumor, hemangioma Benign calcified tumor Mucocystic carcinoma

F, female; M, male; y, years; m, months; FNAC, fine-needle aspiration cytology; CT, computed tomography; FNAB, fine-needle aspiration biopsy; MRI, magnetic resonance imaging; PPD, paraphenylenediamine; FDG-PET/CT, fluoride oxyglucose-positron emission tomography

skin lesions eventually led a treatment more aggressive. In lesions of the head and neck, adherent to the skin that are well demarcated, mainly in the young and females, oral surgeons should suspect pilomatixoma tumors.

Acknowledgements Special thanks to Professor Brad Neville for the English stile review and advise during the diagnostic process.

Compliance with ethical standards

Conflict of interest The authors declare that they have no conflict of interest.

Informed consent The consent of patient was obtained for publication of this case report and images.

Ethical approval All procedures performed in studies involving human participants were in accordance with the ethical standards of the institutional and/or national research committee and with the 1964 Helsinki declaration and its later amendments or comparable ethical standards.

References

- Lee KH, Kim HJ, Suh CH (2000) Pilomatricoma in the head and neck: CT findings in three patients. *J Comput Assist Tomogr* 24: 332–335
- Sinhasan SP, Jadhav CR, Bhat RV, Amaranathan A (2013) Pilomatixoma - presented as hypopigmented tender nodule: diagnosed by FNAC: a case report with review of literature. *Indian J Dermatol* 58:405
- Zloto O, Fabian ID, Vishnevskia Dai V, Ben Simon GJ, Rosner M (2015) Periocular pilomatixoma: a retrospective analysis of 16 cases. *Ophthal Plast Reconstr Surg* 31:19–22
- Makek M, Franklin DJ, Fisch U (1989) Preauricular pilomatixoma: a diagnostic pitfall. *Oral Surg Oral Med Oral Pathol* 68:451–454
- Malherbe A, Chenantais J (1880) Note sur l'epitheliome calcifit: desglandes sebaces. *Progr Med* 8:826–828
- De Rosa DC, Lin-Hurtubise K (2012) Pilomatricoma: an un usual dermatologic neoplasm. *Hawaii J Med Public Health* 71:282–286
- Lever WF, Griesemer RD (1949) Calcifying epithelioma of Malherbe; report of 15 cases, with comments on its differentiation from calcified epidermal cyst and on its histogenesis. *Arch Dermatol Syphilol* 59:506–518
- Forbis R Jr, Helwig EB (1961) Pilomatixoma (calcifying epithelioma). *Arch Dermatol* 83:606–618
- Souto MP, Matsushita MM, Matsushita GM, Souto LR (2013) An unusual presentation of giant pilomatixoma in an adult patient. *J Dermatol Case Rep* 7:56–59
- Whittemore KR, Cohen M (2012) Imaging and review of a large pre-auricular pilomatixoma in a child. *World J Radiol* 4:228–230
- Cappellesso R, Bellan A, Saraggi D, Salmaso R, Ventura L, Fassina A (2015) YAP immunoreactivity is directly related to pilomatixoma size and proliferation rate. *Arch Dermatol Res* 307:379–383
- Rachakonda T, Kacker A, Koizumi J (2010) Pediatric pilomatixoma of the preauricular region. *Acta Cytol* 54:724–726
- Yoshimura Y, Obara S, Mikami T, Matsuda S (1997) Calcifying epithelioma (pilomatixoma) of the head and neck: analysis of 37 cases. *Br J Oral Maxillofac Surg* 35:429–432
- Williams CM, Bozner P, Oliveri CV, Horenstein MG (2003) Melanocytic matricoma: case confirmation of a recently described entity. *J Cutan Pathol* 30:275–278
- Vidyalakshmi S, Aravindhan R (2014) Adenoid cystic carcinoma of the buccal mucosa: a case report with review of literature. *J Clin Diagn Res* 8:266–268
- Aydin S, Bilmez ZE, Erdogan S, Altintoprak N, Kayipmaz S (2016) Complicate giant pilomatixoma of the parotid region. *J Maxillofac Oral Surg* 15:111–115
- Sciandra D, Dispenza F, Porcasi R, Kulamarva G, Saraniti C (2008) Pleomorphic adenoma of the lateral nasal wall: case report. *Acta Otorhinolaryngol Ital* 28:150–153
- Vicente OP, Marqués NA, Aytés LB, Gay Escoda C (2008) Minor salivary gland tumors: a clinicopathological study of 18 cases. *Med Oral Patol Oral Cir Bucal* 13:E582–E588
- Just T, Hingst V, Kreutzer HJ, Pau HW (2005) Hard, expanding preauricular swelling in a 6-year-old child. *HNO* 53:1074–1076
- Bernier FE, Schreiber A, Coulombe J, Hatami A, Marcoux D (2017) Pilomatricoma associated with kabuki syndrome. *Pediatr Dermatol* 34:e26–e27
- Bajpai M, Arora M, Chandolia B (2016) A rare case of pilomatixoma (calcifying epithelioma of Malherbe) of parotid space masquerading as salivary gland tumor. *Iran J Pathol* 11:418–420
- Dutta M, Chatterjee I (2016) A lesson learnt: retrospection in a case of pilomatricoma mimicking as parotid neoplasm. *Einstein (Sao Paulo)* 14:104–105
- Bellafiore S, Tagliavini E, Carlinfante G, Piana S (2016) Pilomatixoma is a diagnostic trap in fine-needle aspiration cytology of the parotid region. *Diagn Cytopathol* 44:516–518
- Bhatt MK, Sommerville R, Ravi Kumar AS (2012) FDG PET/CT appearance of benign pilomatricoma. *Clin Nucl Med* 37:684–686
- Hwang JY, Lee SW, Lee SM (2005) The common ultrasonographic features of pilomatricoma. *J Ultrasound Med* 24:1397–1402
- Yuca K, Kutluhan A, Cankaya H, Akman E (2004) Giant pilomatixoma arising in the preauricular region: a case report. *Kulak Burun Bogaz Ihtis Derg* 12:147–149
- Silva TA, Moraes EF Jr, Consolaro A, Lara VS (2003) Pilomatricoma of the auricular region: case report. *Braz Dent J* 14:223–226
- Sari A, Yavuzer R, Isik I, Latifoglu O, Ataoglu O (2002) Atypical presentation of pilomatricoma: a case report. *Dermatol Surg* 28:603–605
- Phyu KK, Bradley PJ (2001) Pilomatixoma in the parotid region. *Laryngol Otol* 115:1026–1028
- Ooi LL, Sim CS, Soo KC (1992) Calcifying epithelioma of Malherbe—a case report of a large preauricular tumour. *Ann Acad Med Singap* 21:379–381
- Yoshimura Y, Oka M (1990) Pilomatixoma of the preauricular region. *Br J Oral Maxillofac Surg* 28:416–418
- Cianga CM, Cianga P, Dumitrescu GF, Sava A (2016) IL-8, IL-8RA (CXCR1) and IL-8RB (CXCR2) expression in pilomatricoma. *Romanian J Morphol Embryol* 57:59–64